Figure 2c. Achilles tendinopathy



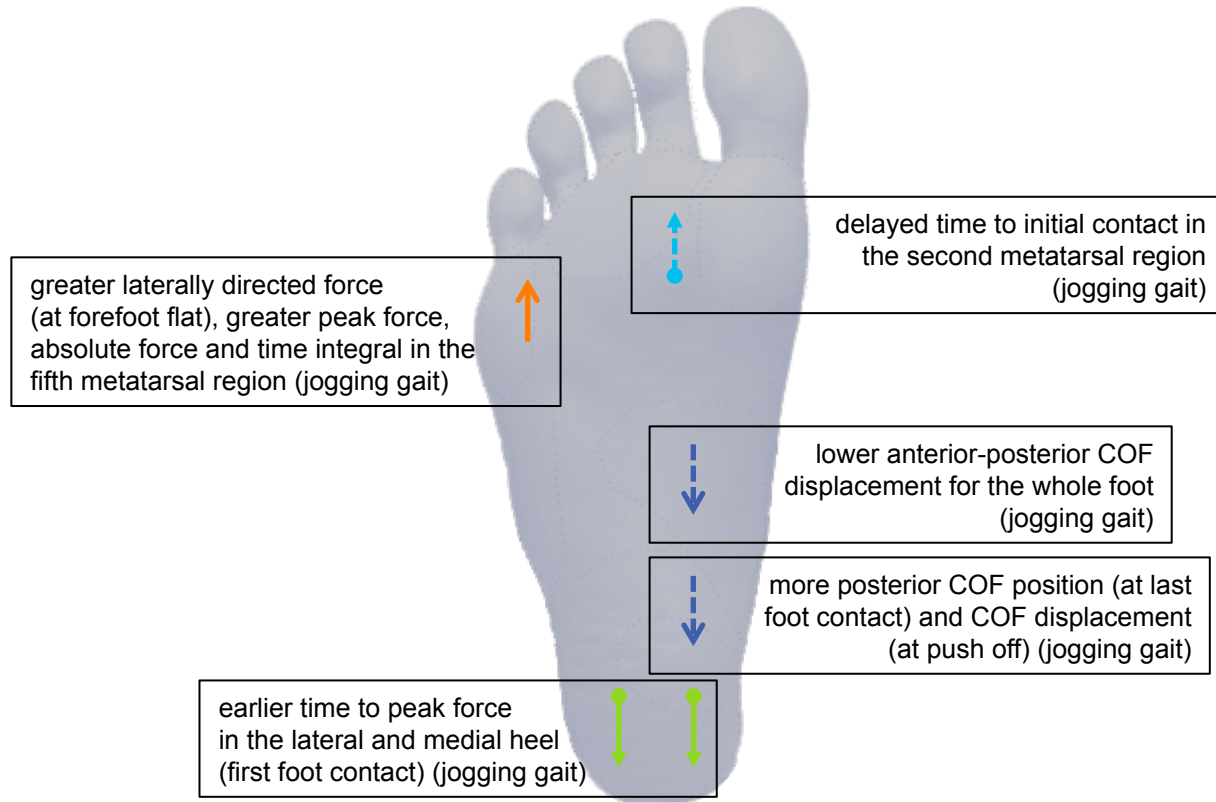

Legend

Force/pressure	
Displacement	
Time to peak force	
Time of contact	
Lower	
Earlier	
Delayed	